CereTom®

Portable 8-slice CT scanner



Neuro Image Gallery



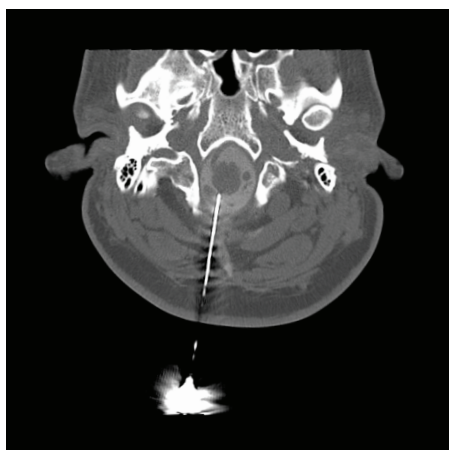

Orthogonal needle biopsy spinal cord



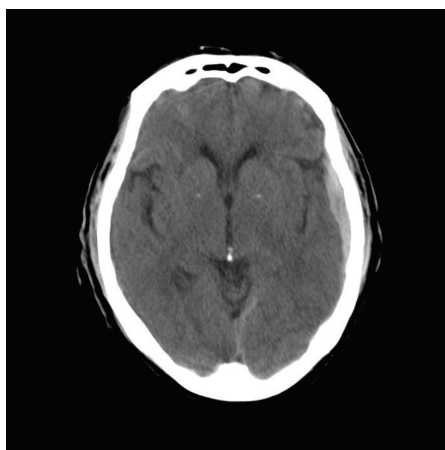

Subdural bleed



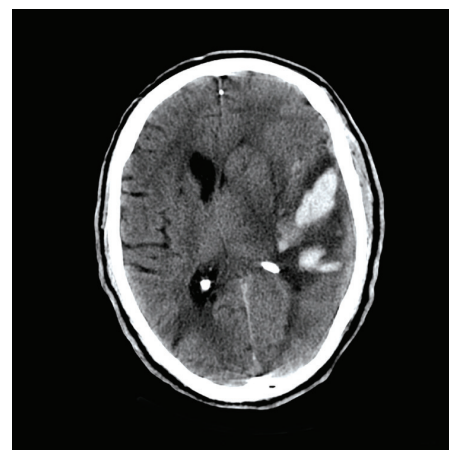

Left temporal lobe hematoma



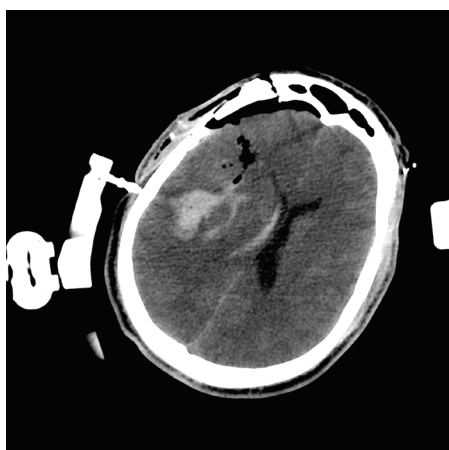

Intraoperative resection and hematoma



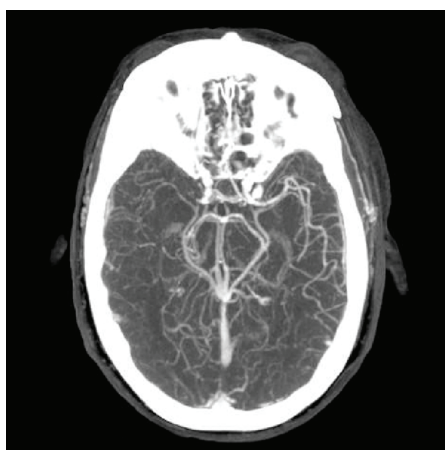

CTA right acute ischemic stroke



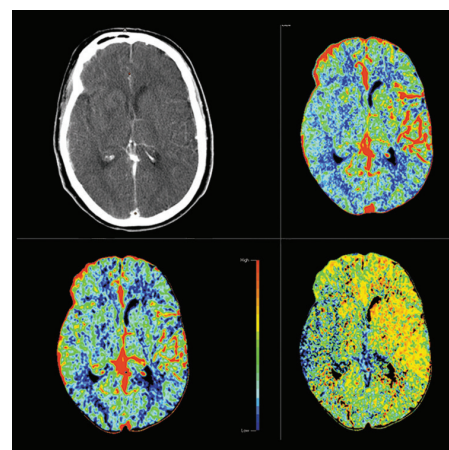

Perfusion Weighted Map (PWM)

CereTom[®]

Portable 8-slice CT scanner



Pediatric Image Gallery



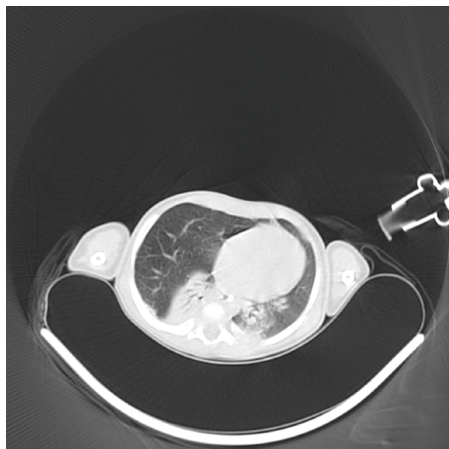

Left pneumothorax



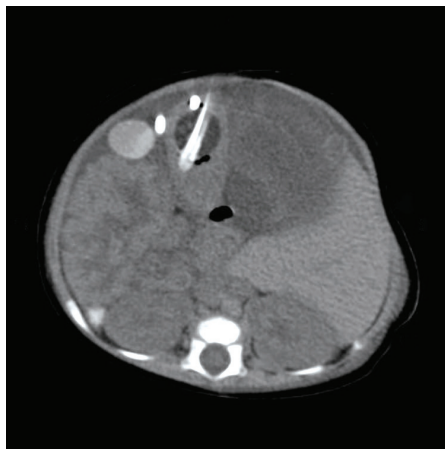

Abdomen with shunt



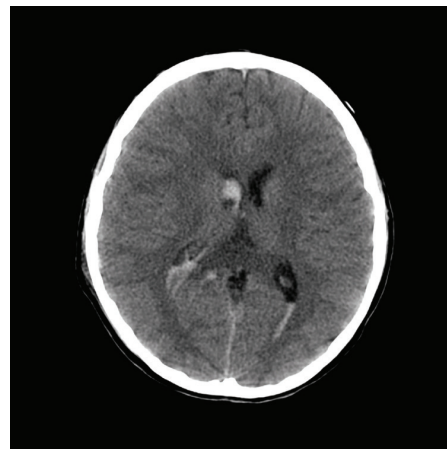

Intraventricular hematoma



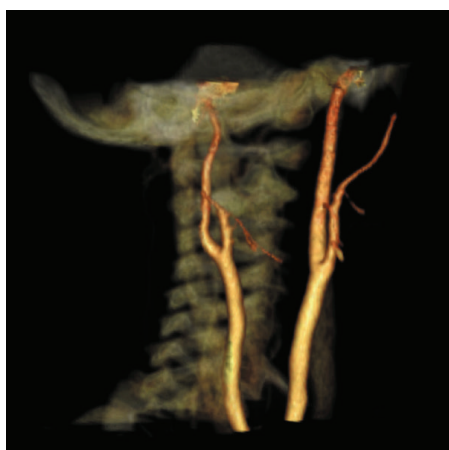

CTA carotid arteries



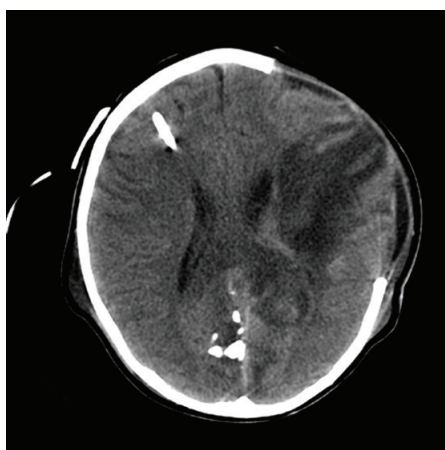

Craniotomy/Encephalitis with shunt



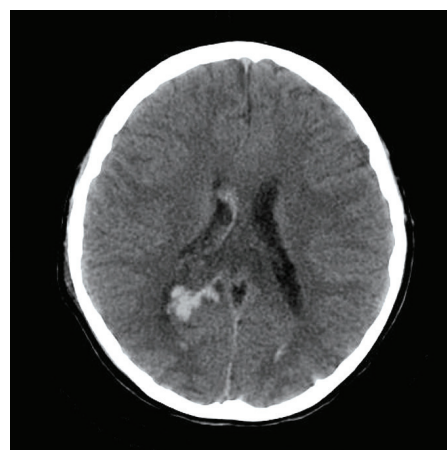

Right hematoma